

## Indian Journal of Cardiovascular Disease in Women



Cardiovascular Images in Cardiology

# Drug-induced Macro-T-Wave Alternans with QTc Prolongation

Sridevi Chigullapali<sup>1</sup>, Ravindra Jain<sup>1</sup>, Rajendra Patil<sup>1</sup>

<sup>1</sup>Department of Cardiology, Dr. D. Y Patil Medical College and Hospital, Pune, Maharashtra, India.

### \*Corresponding author: Sridevi Chigullapali, Department of Cardiology,

Dr. D. Y Patil Medical College and Hospital, Pune, Maharashtra, India.

csridevi2007@rediffmail.com

Received: 29 June 2022 Accepted: 19 September 2022 Published: 17 October 2022

DOI

10.25259/mm\_ijcdw\_470

#### **Quick Response Code:**



A 32-year-old male patient treated with quinidine for falciparum malaria developed macro-T-wave alternans with prolonged QT interval [Figure 1]. ECG changes were normalized after stopping quinidine.

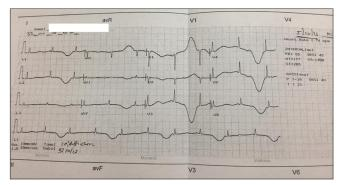

Figure 1: ECG is showing prolonged QTc with T-wave alternans of alternating T-wave polarity.

#### Declaration of patient consent

The authors certify that they have obtained all appropriate patient consent.

#### Financial support and sponsorship

Nil.

#### Conflicts of interest

There are no conflicts of interest.

How to cite this article: Chigullapali S, Jain R, Patil R. Drug-induced macro-T-wave alternans with QTc prolongation. Indian J Cardiovasc Dis Women 2022;7:159.

This is an open-access article distributed under the terms of the Creative Commons Attribution-Non Commercial-Share Alike 4.0 License, which allows others to remix, transform, and build upon the work non-commercially, as long as the author is credited and the new creations are licensed under the identical terms. ©2022 Published by Scientific Scholar on behalf of Indian Journal of Cardiovascular Disease in Women