www.ijcdw.org





Case Report Cardiovascular

## Indian Journal of Cardiovascular Disease in Women



# Infective Endocarditis Presenting as Endogenous Endophthalmitis and Multiple Cerebral Infarcts

Mansoor C. Abdulla<sup>1</sup>

<sup>1</sup>Department of General Medicine, Sultan Qaboos Hospital, Salalah, Oman.

#### \*Corresponding author:

Mansoor C. Abdulla, Department of General Medicine, Sultan Qaboos Hospital, Salalah, Oman.

#### drcamans@gmail.com

Received: 04 January 2024 Accepted: 12 February 2024 Epub Ahead of Print: 03 April 2024 Published: 09 May 2024

DOI 10.25259/IJCDW\_4\_2024

**Quick Response Code:** 



### ABSTRACT

A 60-year-old housewife as admitted with fever, pain and redness in her right eye for 2 days. She had right eye redness with haziness of the cornea, white fibrinous material in the anterior chamber, and vitreous in the posterior segment. She was evaluated and found to have Endogenous Endophthalmitis (EE) with multiple cerebral infarcts due to methicillin-sensitive coagulase-negative *Staphylococcus* endocarditis. The patient received intravitreal injections of vancomycin and ceftazidime. She received cefazolin 2 g thrice daily intravenously. The plan of vitrectomy was suggested as per the advice from the ophthalmologist but the relatives opted for conservative management. The patient went into multiorgan failure with disseminated intravascular coagulation and despite all efforts, she succumbed to her illness. Our patient had two extracardiac manifestations of IE together. The presence of any of these manifestations should raise suspicion of infective endocarditis (IE). We report a case of native mitral valve methicillin-sensitive coagulase-negative *Staphylococcus* endocarditis presenting with extracardiac manifestations. Our case reminds readers to be aware of endocarditis when evaluating patients with extracardiac manifestations like EE.

Keywords: Infective endocarditis, Endogenous endophthalmitis, Cerebral infarcts

## INTRODUCTION

Infective endocarditis (IE) remains a major clinical problem, with high mortality rates due to the potential complications. Endophthalmitis is usually caused by ocular surgery or penetrating trauma. Endogenous endophthalmitis (EE) is due to the hematogenous spread of bacteria from a remote primary source. IE can present a wide range of manifestations and prompt recognition is essential for proper management and minimizing mortality. We present a case of IE presenting with EE and multiple cerebral infarcts.

### CASE REPORT

A 60-year-old housewife was admitted with fever, pain, and redness in her right eye for 2 days. She had right lower limb pain with pustules over it 3 days before the onset of fever and eye pain. On the day of admission, she had two episodes of generalized tonic-clonic seizures. She had diabetes mellitus, hypertension, and diabetic nephropathy in the past. She had no sick contacts and had no history of addictions. On examination, she had a high-grade fever of 100° F, tachycardia, tachypnea, and normal blood pressure, and was maintaining oxygen saturation with room air. She had right eye redness with the haziness of the cornea [Figure 1a], white

This is an open-access article distributed under the terms of the Creative Commons Attribution-Non Commercial-Share Alike 4.0 License, which allows others to remix, transform, and build upon the work non-commercially, as long as the author is credited and the new creations are licensed under the identical terms. ©2024 Published by Scientific Scholar on behalf of Indian Journal of Cardiovascular Disease in Women

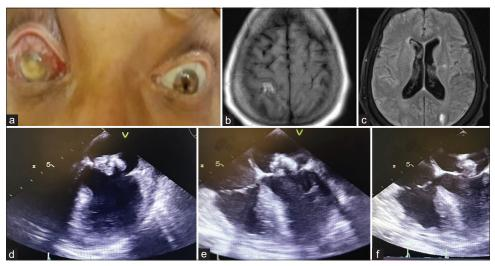

**Figure 1:** (a) Right eye clinical photograph showing endophthalmitis, (b and c) Magnetic resonance imaging of the brain showing hyperintense areas in the right frontoparietal and left occipital regions in the fluid attenuated inversion recovery images. (d-f) Transesophageal echocardiogram showing vegetation over the mitral leaflet.

fibrinous material in the anterior chamber, and vitreous in the posterior segment. The right lower limb was swollen with a local rise of temperature, and tenderness, and had few pustules. She was fully conscious and oriented, was moving all four limbs, had bilateral extensor plantar response, and exaggerated deep tendon reflexes. The rest of the systemic examination was unremarkable.

Hemoglobin was 12.7g/dL, total white blood cell count 20,500/µL with predominant neutrophils, platelet count  $2.5 \times 10^{9}$ /L, and C-reactive protein was 298 mg/L (normal range 0-5 mg/L). Urinalysis showed 2+ albuminuria, three leukocytes/high power field, five red blood cells, and no casts. Her creatinine was 4.4 mg/dL (reference 0.8 - 1.0 mg/dL), sodium 131 mmoL/l, and potassium 4.3 mmoL/l. The rest of the biochemical parameters were normal. Chest X-ray and electrocardiogram were normal. Ultrasonography abdomen was normal. Magnetic resonance imaging of the brain showed hyperintense areas in the right frontoparietal and left occipital regions in the T2-weighted and fluid-attenuated inversion recovery images with diffusion restriction suggesting infarcts [Figures 1b and c). The presence of EE, with multiple cerebral infarcts and bacteremia, suggested endocarditis. The transesophageal echocardiogram showed vegetation over the mitral leaflet with moderate mitral regurgitation [Figures 1d-f]. Cultures from the right eye's blood, pus, and aqueous humor showed growth of methicillin-sensitive coagulase-negative Staphylococcus. The patient received intravitreal injections of vancomycin and ceftazidime. She received cefazolin 2 g thrice daily intravenously. The plan of vitrectomy was suggested as per the advice from the ophthalmologist, but the relatives opted for conservative management. The patient went into multiorgan failure

with disseminated intravascular coagulation and despite all efforts, she succumbed to her illness.

#### DISCUSSION

Ocular manifestations of IE include Roth spots, conjunctival hemorrhages, chorioretinitis endophthalmitis, and Litten spots.<sup>[1]</sup> EE is a rare ocular manifestation of IE with high mortality rates that usually result in visionthreatening sequelae.<sup>[2]</sup> EE is caused by the metastatic spread of the infectious process from an extraocular site or following intravenous administration of a contaminated solution.<sup>[2]</sup> EE accounts for only 5-7% of endophthalmitis cases and has a high mortality rate of up to 29% with poor visual acuity outcomes.<sup>[3]</sup> EE is usually seen in patients with diabetes or cardiac diseases and malignancy.<sup>[4]</sup> IE is considered to be the most common primary site of infection leading to EE after meningitis. Patients with EE should undergo transesophageal echo to look for IE. Neurologic complications of IE include hemorrhagic and ischemic infarcts, microhemorrhages, mycotic aneurysms, infectious arteriopathy, meningitis, brain and spinal abscesses, and vertebral osteomyelitis.<sup>[5]</sup>

Our patient had two extracardiac manifestations of IE together. The presence of any of these manifestations should raise suspicion of IE. We report a case of native mitral valve methicillin-sensitive coagulase-negative *Staphylococcus* endocarditis presenting with extracardiac manifestations. This case highlights the importance of maintaining a high index of suspicion for IE in patients presenting with EE. Patients presenting with EE should undergo a transthoracic or transesophageal echocardiogram to look for IE.

#### CONCLUSION

Our patient had two extracardiac manifestations of IE together. The presence of any of these manifestations should raise suspicion of IE. We report a case of native mitral valve methicillin-sensitive coagulase-negative staphylococcus endocarditis presenting with extracardiac manifestations. Our case reminds readers to be aware of endocarditis when evaluating patients with extracardiac manifestations like EE.

#### **Ethical approval**

The Institutional Review Board approval is not required.

#### **Declaration of patient consent**

The authors certify that they have obtained all appropriate patient consent forms.

#### Financial support and sponsorship

Nil.

#### **Conflicts of interest**

There are no conflicts of interest.

## Use of artificial intelligence (AI)-assisted technology for manuscript preparation

The authors confirm that there was no use of artificial intelligence (AI)-assisted technology for assisting in the writing or editing of the manuscript and no images were manipulated using AI.

#### REFERENCES

- 1. Loughrey PB, Armstrong D, Lockhart CJ. Classical Eye Signs in Bacterial Endocarditis. QJM Int J Med 2015;108:909-10.
- 2. Villasmil RJ, Lattanzio N, Burns K, Alkayali T. More than Meets the Eye: Infective Endocarditis Presenting as Endogenous Endophthalmitis. Cureus 2021;13:e14745.
- Schiedler V, Scott IU, Flynn HW Jr., Davis JL, Benz MS, Miller D. Culture-proven Endogenous Endophthalmitis: Clinical Features and Visual Acuity Outcomes. Am J Ophthalmol 2004;137:725-31.
- Okada AA, Johnson RP, Liles WC, D'Amico DJ, Baker AS. Endogenous Bacterial Endophthalmitis. Report of a Ten-year Retrospective Study. Ophthalmology 1994;101:832-8.
- Morris NA, Matiello M, Lyons JL, Samuels MA. Neurologic Complications in Infective Endocarditis: Identification, Management, and Impact on Cardiac Surgery. Neurohospitalist 2014;4:213-22.

How to cite this article: Abdulla MC. Infective Endocarditis Presenting as Endogenous Endophthalmitis and Multiple Cerebral Infarcts. Indian J Cardiovasc Dis Women. 2024;9:109-11. doi: 10.25259/IJCDW\_4\_2024