

Iatrogenic Radial Arteriovenous Fistula Secondary to Transradial Coronary Angiography: A Case Report

complication and help in managing once it occurs.

Satish Kumar Rao V.¹ Srinivas Bhyravavajhala¹ Ramakrishna Narayanan² Sreekanth Yerram^{1,0}

¹Department of Cardiology, Nizam's Institute of Medical Sciences, Hyderabad, Telangana, India

²Department of Radiology, Nizam's Institute of Medical Sciences, Hyderabad, Telangana, India

Address for correspondence Sreekanth Yerram, MD, DM, Department of Cardiology, Nizam's Institute of Medical Sciences, Speciality block, 2nd floor, Panjagutta, Hyderabad, Telangana, India (e-mail: sreeyerram@gmail.com).

Ind | Car Dis Wom 2020;5:53-56

Abstract

Transradial access is the commonly followed route for performing percutaneous coronary diagnostic and angioplasty interventions. Transradial access has drastically decreased the vascular access site complications when compared with the transfemoral access. Arteriovenous fistula developing at the transradial access site is one of the rare complications. The risk factors and the mechanism of development are not entirely known. We present a rare case of a 63-year-old female developing radiocephalic fistula a few days after transradial coronary angiography and discuss management.

The transradial route is preferred for cardiovascular interventions. Complications aris-

ing out of this are rare even though this route is widely used. Arteriovenous fistula is one of the rare complications, and the mechanisms causing it are not always clearly

evident. This report will elaborate on the possible causes and steps to prevent this

Keywords

- transradial
- cardiac catheterization
- ► angioplasty
- ► arteriovenous fistula

Introduction

Coronary angiography and interventions are performed via the transradial access, which is gaining rapid popularity and is considered to be the recommended vascular access for coronary interventions. Anatomically, radial artery is a quite a superficial and easily compressible vessel, whereas the femoral vessel is quite deep and difficult to compress and has been proven to decrease the rate of major access site bleeding and mortality.¹ In transradial artery (TRA) access, there is an increase in patient comfort, decreased usage of resources, and time for ambulation. Vascular access site complications such as access site hematomas, retroperitoneal hematomas, pseudoaneurysms, arteriovenous fistula (AVF), and arterial dissection are commonly seen at the femoral artery access site than at the radial access site. We, hereby, present a rare case of an iatrogenic AVF, developing as an early complication of transradial diagnostic angiography, whose management is discussed.

Case Report

A 63-year-old female known hypertensive for the past 10 years on regular medication presented with chest pain on

exertion and shortness of breath over a duration of 4 months. She underwent elective coronary angiography after the stress test was positive for inducible ischemia. A normal Allen's test confirmed dual arterial supply of the palmar arch, and angiography was performed using a 6-French Radifocus Introducer II Transradial Kit - Introducer sheath (Terumo Inc) through the right radial artery access. After completion of angiography, the radial artery sheath was removed immediately and hemostasis was achieved by compressive dressing on the radial artery, which was removed once access site hemostasis was achieved. Palpable thrill was noticed at the right radial puncture site on routine physical examination. Circulatory compromise was not noted on the hand, and the performance of Allen's test remained normal. Color Doppler ultrasound imaging was suggestive of an iatrogenic AVF with turbulent and high-flow velocity at the site of communication. It revealed a fistulous communicating tract between the right radial artery and adjacent subcutaneous vein, which suggested radial arteriovenous fistula (>Fig. 1).

Pulsed wave ultrasound image sampling the cephalic vein in the midforearm, showing arterialized flow (**Fig. 2**).

Upper extremity computed tomography (CT) angiography was performed, which is suggestive of fistulous

©2020 Women in Cardiology and **Related Sciences**



Published online March 19, 2020

DOI https://doi.org/ 10.1055/s-0040-1708566.

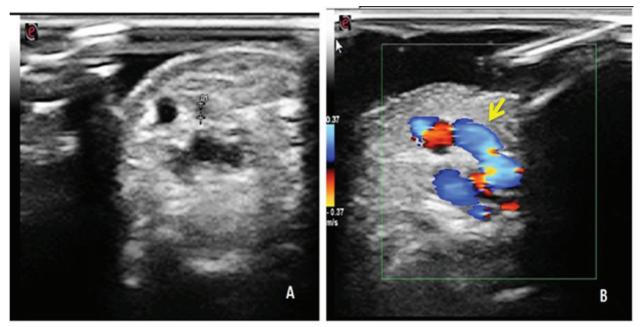

Fig. 1 Grayscale (A) and Color Doppler (B) ultrasound images, showing an anechoic linear fistulous tract (white arrow) and extending between the radial artery to the cephalic vein at the wrist which shows pulsatile flow.

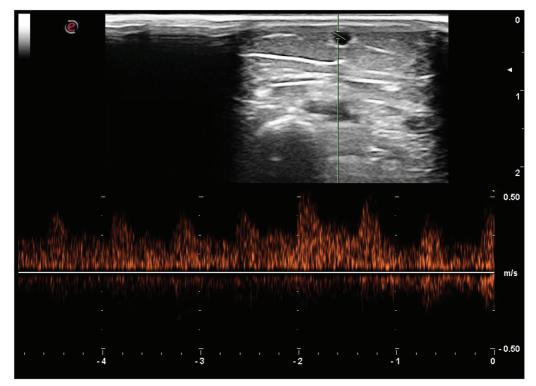

Fig. 2 Pulsed wave ultrasound image sampling the cephalic vein in midforearm, showing arterialized flow.

communication between artery and vein, and CT angiogram 3D-shaded surface display images show the small, contrast-filled fistulous tract (white arrow), extending between the radial artery and cephalic vein at the wrist (**- Fig. 3**).

Compressive bandage was applied, which resulted in the obliteration of the fistula. The percutaneous intervention was performed through the femoral route.

Discussion

The transradial access site, which is used for coronary interventions, is becoming an increasingly common technique since it was first introduced by Campeau in 1989.²⁻⁴ A rival study showed that only 5 (0.14%) of the 3514 patients who underwent transfemoral percutaneous coronary intervention (PCI) developed AVF, but none of the 3507 patients who

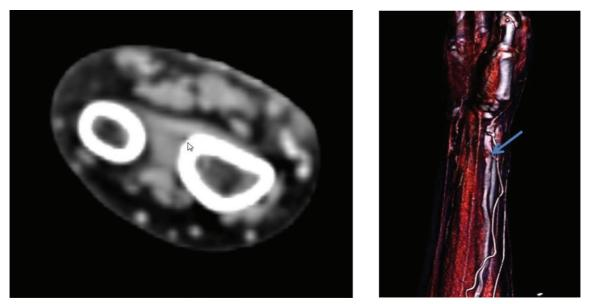

Fig. 3 CT angiogram axial (A) and 3D-shaded surface display (B) images, showing the small contrast-filled fistulous tract (white arrow), extending between the radial artery and cephalic vein at the wrist.

underwent transradial artery developed AVF.⁵ In a large case series of 10,324 patients by Tatli et al, only four cases of AVF were documented, which suggested a very low-incidence of AVF development, complicating transradial coronary angiography.⁶

Kelm et al⁷ demonstrated that age above 60 years, female sex, hypertension, prolonged coumadin therapy, and high-heparin dosage during the procedure are the factors which are predisposing for the development of iatrogenic femoral AVFs. These predisposing factors cause delay in the process of healing at punctured artery access sites. Interestingly, other than the female gender, our patient had no other predisposing factors, and her radial artery was accessed after the first puncture. The pathogenesis of iatrogenic AVF is the same in either extremity, upper or lower. Needle deviation during access site puncture through a venous tributary may lead to an unnoticed artery and vein puncture. Almost many of these communications spontaneously seal the artery and vein. However, when there is a persistent communication between the artery and vein, an iatrogenic AVF may form. Iatrogenic AVFs after obtaining transradial access is an infrequently reported complication (0.08%), absence of large veins near the radial artery may be the possible explanation for very low occurence.8

Radial AVF is generally asymptomatic, and it may present with a pulsatile mass, thrill, or bruit heard over the wrist.^{9,10} latrogenic radial AVFs commonly have very smaller shunt volumes, unlike seen in hemodialysis fistulae or large AV fistula, wherein significant hemodynamic changes occur. The time to diagnose AVF is variable, lasting from weeks up to a year after the intervention. latrogenic AVF in our patient was identified early after the intervention.

Incidence of iatrogenic AVF can be reduced by decreasing the usage of the same artery multiple times and using smaller arterial sheath when compared with the arterial diameter. Standard screening modality for patients diagnosed with iatrogenic AVFs is Duplex ultrasonography. CT angiogram usage is gradually increasing because it is minimally invasive, fast, and not dependent on the operator. CT angiography scores by demonstrating the exact spatial relations between the radial artery, superficial veins, and surrounding structures around the AVF, which helps in understanding the mechanism of development of AVF.

The treatment modalities for patients who have persistent iatrogenic AVF are conservative therapy, compression using ultrasound guided probe, placement of a covered stent and, lastly, surgical repair. Mechanical compression resolved 75 percent of the radial AV fistula cases reported by Tatli et al.⁶

Conclusion

The development of iatrogenic AVF has a very low reported incidence of vascular complications after transradial coronary interventions. Radial AVF is not intervened as long as it is of no inconvenience to the patient, is not enlarging, and not causing any complications; it can be treated conservatively without undergoing any intervention.

Conflict of Interest

None.

References

- 1 Jolly SS, Amlani S, Hamon M, Yusuf S, Mehta SR. Radial versus femoral access for coronary angiography or intervention and the impact on major bleeding and ischemic events: a systematic review and meta-analysis of randomized trials. Am Heart J 2009;157(1):132–140
- 2 Campeau L. Percutaneous radial artery approach for coronary angiography. Cathet Cardiovasc Diagn 1989;16:3–7
- 3 Agostoni P, Biondi-Zoccai GG, de Benedictis ML, et al. Radial versus femoral approach for percutaneous coronary diagnostic and interventional procedures; Systematic overview

and meta-analysis of randomized trials. J Am Coll Cardiol 2004;44(2):349–356 $\,$

- 4 Brueck M, Bandorski D, Kramer W, Wieczorek M, Höltgen R, Tillmanns H. A randomized comparison of transradial versus transfemoral approach for coronary angiography and angioplasty. JACC Cardiovasc Interv 2009;2(11):1047–1054
- 5 Jolly SS, Yusuf S, Cairns J, et al; RIVAL trial group. Radial versus femoral access for coronary angiography and intervention in patients with acute coronary syndromes (RIVAL): a randomised, parallel group, multicentre trial. Lancet 2011;377(9775):1409–1420
- 6 Tatli E, Buturak A, Cakar A, et al. Unusual vascular complications associated with transradial coronary procedures among 10,324 patients: case based experience and treatment options. J Interv Cardiol 2015;28(3):305–312
- 7 Kelm M, Perings SM, Jax T, et al. Incidence and clinical outcome of iatrogenic femoral arteriovenous fistulas: implications for risk stratification and treatment. J Am Coll Cardiol 2002;40(2):291–297
- 8 Burzotta F, Trani C, Mazzari MA, et al. Vascular complications and access crossover in 10,676 transradial percutaneous coronary procedures. Am Heart J 2012;163(2):230–238
- 9 Spence MS, Byrne J, Haegeli L, Mildenberger R, Kinloch D. Rare access site complications following transradial coronary intervention. Can J Cardiol 2009;25(6):e206
- 10 Kanei Y, Kwan T, Nakra NC, et al. Transradial cardiac catheterization: a review of access site complications. Catheter Cardiovasc Interv 2011;78(6):840–846