

WCC 2017- C- 107: A SYMPTOMATIC COARCTATION OF AORTA IN A 58 YEAR OLD WOMAN – A CASE REPORT

K. Venkateswara Rao, O.Adikesava Naidu, K. M. K. Reddy

INTRODUCTION:

Coarctation of aorta is defined as congenital narrowing of any part of the descending thoracic or abdominal aorta. It typically refers to narrowing of proximal thoracic aorta at the level of the ductus or ligamentumarteriosum. Coarctation of aorta accounts for about 5–10% of all congenital heart disease and has an incidence of 20–60 patients per 100,000 live births. It is more frequent among males, with amale: female ratio ranging from 1.4:1 to3:1.

Coarctation of aorta usually produces significant symptoms in early infancy and childhood. Among those who survive to adulthood, more than a quarter die by 20 years and a half by 30 years; and more than three quarters by 50 years.

We present a case of 58 year old woman who came with complaints of shortness of breath and chest discomfort. She is a known diabetic and hypertensive with no significant family history. On clinical examination her blood pressure was 120/70 mm Hg, bilateral radial pulses were palpable and femoral pulses were feeble bilaterally. A grade 2/6 systolic murmur was identified at left second intercostals space along with a grade 3/6 ejection systolic murmur at thebase of the heart. On further evaluation, ECG showed left ventricular hypertrophy. 2D echo revealed concentric LVH, a peak pressure gradient of 50 mm of Hg in the descending aorta and a continuous wave Doppler across aortic valve was 5m/sec. Coronary angiogram confirmed Coarctation of aorta distal to theorigin of left subclavian artery.

Article received on 25 FEB 2017, published on 08 MAR 2017.

K. Venkateswara Rao 1, O.Adikesava Naidu 2, K. M. K. Reddy3

¹PG Student , Department of Cardiology, Osmania Medical College and Government Hospital, India

 $^2\mbox{Asso.professor}$, Department of cardiology, Osmania Medical College and government hospital, India

HOD & Professor, Department of cardiology, Osmania Medical College and government hospital, India

Corresponding Author : K.Venkateswara Rao

Email: kvrao5113@gmail.com

Fig1: ECG showing Left Ventricular Hypertrophy.

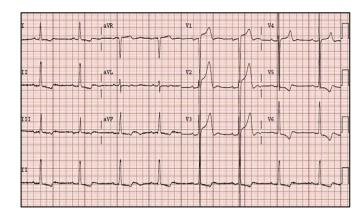

Fig 2: Apical five chamber view showing severe aortic stenosis.

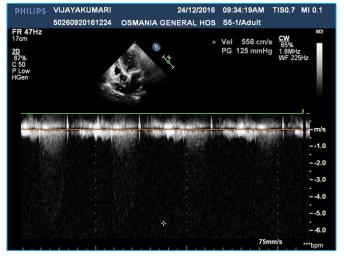



Fig 3: Suprasternal long axis view

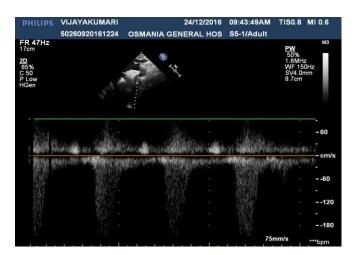

Fig 4: Color flow image showing turbulence and acceleration of flow at Coarctation.

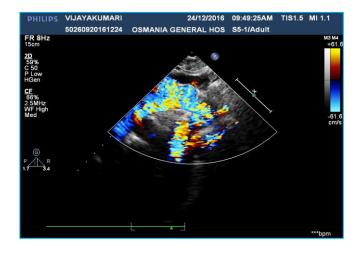

Fig 5: Angiogram AP view showing Coarctation of aorta

