www.ijcdw.org





Case Report Cardiovascular

# Indian Journal of Cardiovascular Disease in Women



# A Rare Cause of Right Heart Failure

Kolichala Ashwini<sup>1</sup>, Rajendra Betham<sup>1</sup>, Srikanth Nathani<sup>1</sup>

<sup>1</sup>Department of Cardiology, Guntur Medical College, Guntur, Andhra Pradesh, India.

\*Corresponding author:

Dr. Rajendra Betham, Department of Cardiology, Guntur Medical College, Guntur, Andhra Pradesh, India.

dr.b.rajendra@gmail.com

Received: 10 July 2024 Accepted: 25 July 2024 EPub Ahead of Print: 13 August 2024 Published: 28 September 2024

DOI 10.25259/IJCDW\_39\_2024

**Quick Response Code:** 



# ABSTRACT

A 63-year-old female presented with the right heart failure, on evaluation, a two-dimensional echocardiogram showed a huge left atrial mass causing pseudo-obstruction and right ventricular (RV) failure. Following stabilization and prompt tumor excision, the patient's RV dysfunction improved. Atrial myxomas can manifest as constitutional embolic or obstructive symptoms. Usually, the right-sided myxomas cause RV dysfunction, but, in this case, atrial myxoma caused RV dysfunction with timely intervention the outcome became better.

Keywords: Right heart failure, Left atria, Echocardiogram, Pulmonary arterial hypertension, Pseudo-obstruction

# INTRODUCTION

The most frequent benign heart tumor is myxoma. Although myxomas can develop from any chamber, left atrium (LA) is the most prevalent. Myxoma cells may have originated from pluripotent mesenchymal cells in the fossa ovalis, and as a result, they express a range of antigenic markers.<sup>[1]</sup> The typical age of presentation is between the fifth and sixth decade, with female preponderance. Myxomas can cause constitutional, embolic, or obstructional symptoms.

### CASE REPORT

We are presenting a 63-year-old female patient who has been complaining of shortness of breath, that is, New York Heart Association Class III and bilateral pedal edema for the past 10 days. She was evaluated for identical concerns; her hemoglobin was 10 g/dL, and her liver and renal function tests were within normal ranges. Chest radiography demonstrated cardiomegaly and pulmonary edema. Her electrocardiogram (ECG) indicated right-axis deviation and T-wave inversions in the anterior leads. A two-dimensional echocardiography revealed a massive mass that encompassed the whole LA, was freely movable, attached to inter atrial septum, and protruded into the left ventricle, generating obstructive symptoms,<sup>[2,3]</sup> as well as significant tricuspid regurgitation jet velocity is 3.5 and right ventricle dysfunction in the form of tricuspid annular plane systolic excursion 12 mm with dilated inferior vena cava with normal left ventricular function [Figure 1]. Because the patient is 63 years old, we performed a coronary angiography following stabilization, which revealed normal coronaries. She was subsequently referred to cardiothoracic surgery for excision. They removed that tumor. (Biopsy of tumor in Figure 2). Now that, she has been on follow-up, her right ventricular dysfunction has improved.

This is an open-access article distributed under the terms of the Creative Commons Attribution-Non Commercial-Share Alike 4.0 License, which allows others to remix, transform, and build upon the work non-commercially, as long as the author is credited and the new creations are licensed under the identical terms. ©2024 Published by Scientific Scholar on behalf of Indian Journal of Cardiovascular Disease in Women

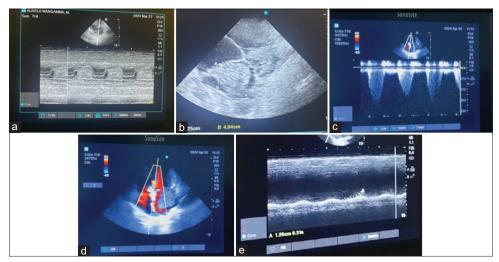

**Figure 1:** (a) M mode of two-dimensional echocardiogram, (b) two-dimensional echocardiogram showing left atrium myxoma, (c) four-chamber view showing tricuspid regurgitant jet, (d) color Doppler of apical four-chamber view showing tricuspid regurgitation, and (e) tricuspid annular plane systolic excursion of the patient showing right ventricular dysfunction.

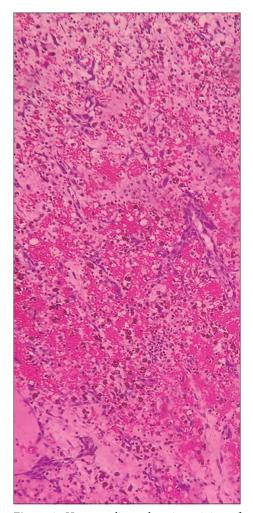

**Figure 2:** Hematoxylin and eosin staining of biopsy of the left atrium myxoma.

#### DISCUSSION

Cardiac myxomas are the most frequent benign heart tumors that can be functionally malignant by obstruction and embolism. They can be sporadic or familial, with the former being the most prevalent appearance.<sup>[3]</sup> Sporadic atrial myxomas normally develop from the interatrial septum alone. Familial originates from atypical places, and many are rarely found on heart valves linked with the carney complex, which is autosomal dominant due to mutations in genes encoding the cyclic AMPdependent protein kinase type 1 alpha regulatory subunit.<sup>[4]</sup> Myxomas are prone to fragmentation<sup>[5]</sup> and embolism.<sup>[6]</sup>

Despite the non-specificity of ECG results, echocardiography is frequently necessary for diagnosis.<sup>[7]</sup> While computed tomography chest imaging can distinguish between a tumor and a thrombus, magnetic resonance imaging helps determine the size and location of tumors.<sup>[8]</sup> Myxomas frequently necessitate immediate surgery.

#### CONCLUSION

Myxomas might present with obstructive symptoms as their earliest presentation. The left-sided myxomas can cause right heart failure by generating a pseudo-stenotic lesion.

#### **Ethical approval**

The Institutional Review Board approval is not required.

#### **Declaration of patient consent**

The authors certify that they have obtained all appropriate patient consent.

#### Financial support and sponsorship

Nil.

#### **Conflicts of interest**

There are no conflicts of interest.

# Use of artificial intelligence (AI)-assisted technology for manuscript preparation

The authors confirm that there was no use of artificial intelligence (AI)-assisted technology for assisting in the writing or editing of the manuscript and no images were manipulated using AI.

### REFERENCES

- 1. Velez Torres JM, Martinez Duarte E, Diaz-Perez JA, Rosenberg AE. Cardiac Myxoma: Review and Update of Contemporary Immunohistochemical Markers and Molecular Pathology. Adv Anat Pathol 2020;27:380-4.
- 2. Theodoropoulos KC, Masoero G, Pagnano G, Walker N, Papachristidis A, Monaghan MJ. Mitral Pseudostenosis Due to a Large Left Atrial Myxoma. J Geriatr Cardiol 2018;15:244-5.

- 3. Shimizu Y, Itoda Y, Higashikuni Y, Kadowaki Y, Saito A, Fujita H, *et al.* Giant Left Atrial Myxoma that Caused Mitral Valve Obstruction and Pulmonary Hypertension. Int J Cardiol 2015;199:38-9.
- 4. Jain D, Maleszewski JJ, Halushka MK. Benign Cardiac Tumors and Tumorlike Conditions. Ann Diagn Pathol 2010;14:215-30.
- 5. Al-Mateen M, Hood M, Trippel D, Insalaco SJ, Otto RK, Vitikainen KJ. Cerebral Embolism from Atrial Myxoma in Pediatric Patients. Pediatrics 2003;112:e162-7.
- Wagner WL, Manz M, Steudel A, Kirchhoff PG, Lüderitz B. Noninvasive Diagnosis of Bilocular Left Atrial and Right Ventricular Myxoma of the Heart. Z Kardiol 1988;77:251-5.
- Garcia-Carretero R, Naranjo-Mansilla G, Luna-Heredia E, Arias-Baldo P, Beamonte-Vela BN. Incidental Finding of a Left Atrial Myxoma While Characterising an Autoimmune Disease. J Crit Care Med (Targu Mures) 2018;4:64-7.
- 8. Bussani R, Castrichini M, Restivo L, Fabris E, Porcari A, Ferro F, *et al.* Cardiac Tumors: Diagnosis, Prognosis, and Treatment. Curr Cardiol Rep 2020;22:169.

How to cite this article: Ashwini K, Betham R, Nathani S. A Rare Cause of Right Heart Failure. Indian J Cardiovasc Dis Women. 2024;9:185-7. doi: 10.25259/IJCDW\_39\_2024