

## WCC 2017-C-110: CTO & BIFURCATION STENTING

A.Sivaramakrishna

Adinarayana 47 M of age , HTN, diagnosed as CAD with Chronic stable angina ECG shows ST depressions anterior leads 2d echo shows hypokinesia in LAD territory & Mild LV systolic dysfunction CAG shown LAD Proximal total occlusion RAMUS Proximal 90% LCX dominant distal 90% , RCA Non dominant LMCA was engaged with 7F EBU3.0, LAD lesion was crossed with PILOT 50, 0.014\*190CM ramus was crossed with BMW 0.014\*190cm LAS was Predilated 1.5\* 8 & 2.0\*8mm, RAMUS was dilated with 2.0\*8 simultaneous 2 stents in LAD RAMUS in V Stenting stataregy with supraflex 2.75\*40, RAMUS indolimus 2.75\*24mm respectively, Post dilatation in LAD 3.0\*12, Ramus 2.75\*8, final kissing was done. Post stent TIMI III flow achived.



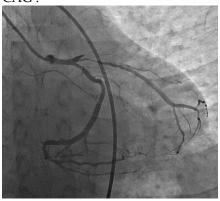

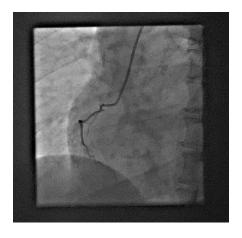

Article received on 01 JAN 2017, published on 31JAN 2017.

A. Siva Rma Krishna¹
¹Assistant Professor, Department of Cardiology, Guntur Medical College, India Corresponding Author: A. Siva Rama Krishna
Email: drsrkarikeri@gmail.com



















