

Indian Journal of Cardiovascular Disease in Women

Images in Cardiology

Infective Endocarditis-Aortic Root Abscess

Shaik Abdul Samad¹, C. Kapil Karthikeya Reddy¹

¹Department of Cardiology, Nizams Institute of Medical Sciences, Hyderabad, Telangana, India.

***Corresponding author:**

Shaik Abdul Samad,
Department of Cardiology,
Nizams Institute of Medical
Sciences, Hyderabad,
Telangana, India.

abdulsamad9392@gmail.com

Received : 15 September 2022

Accepted : 19 September 2022

Published : 17 October 2022

DOI

10.25259/IJCDW_6_2022

Quick Response Code:



A 25 year/male with MRSA infective endocarditis of aortic valve with root abscess [Figures 1 and 2]^[1,2]

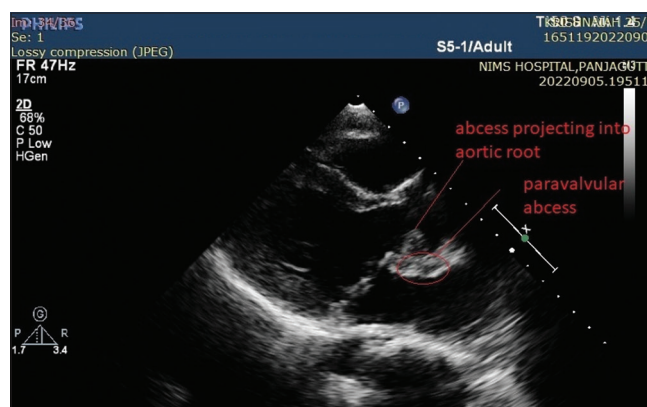

Figure 1: TTE PLAX view showing paravalvular abscess projecting into aortic root.

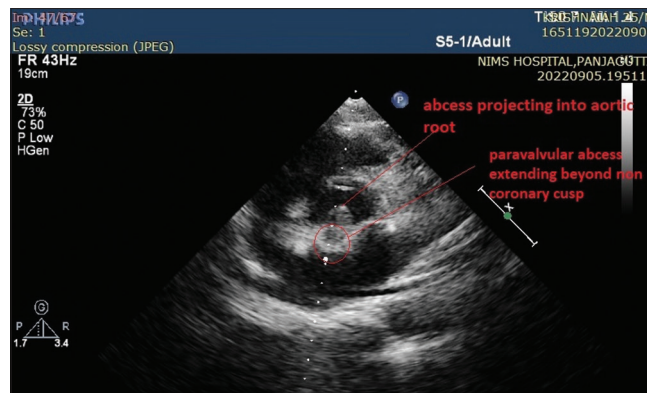

Figure 2: TTE PSAX view showing paravalvular abscess extending beyond non-coronary cusp.

Declaration of patient consent

Patients' consent not required as there are no patients in this study.

Financial support and sponsorship

Nil.

This is an open-access article distributed under the terms of the Creative Commons Attribution-Non Commercial-Share Alike 4.0 License, which allows others to remix, transform, and build upon the work non-commercially, as long as the author is credited and the new creations are licensed under the identical terms.

©2022 Published by Scientific Scholar on behalf of Indian Journal of Cardiovascular Disease in Women

Conflicts of interest

There are no conflicts of interest.

REFERENCES

1. Chan KL. Early clinical course and long-term outcome of patients with infective endocarditis complicated by perivalvular abscess. *CMAJ* 2002;167:19-24.

2. Spiliopoulos K, Haschemi A, Fink G, Kemkes BM. Infective endocarditis complicated by paravalvular abscess: A surgical challenge. An 11-year single center experience. *Heart Surg Forum* 2010;13:E67-73.

How to cite this article: Samad SA, Reddy KK. Infective endocarditis-aortic root abscess. *Indian J Cardiovasc Dis Women* 2022;7:160-1.